# Findings from a Hedgehog

Paola Cazzini<sup>1</sup>

Contributors: Sheryl Coutermarsh-Ott<sup>1</sup>, Laila Proença<sup>2</sup>, Stephen Divers<sup>2</sup>, Uriel Blas-Machado<sup>1-3</sup>, Bridget Garner<sup>1</sup>

1. Department of Pathology, College of Veterinary Medicine, University of Georgia, Athens, GA, United States; 2. Department of Small Animal Medicine and Surgery, College of Veterinary Medicine, University of Georgia, Athens, GA, United States; 3. Georgia Laboratory Animal Diagnostic Services, Athens Veterinary Diagnostic Laboratory, College of Veterinary Medicine, University of Georgia, Athens, GA, United States;

#### SIGNALMENT:

3-year-old African pigmy hedgehog

#### **HISTORY AND CLINICAL FINDINGS:**

History of anorexia, weakness, weight loss, behavioral change, ataxia, and cervical and abdominal masses. Skin mites were observed.

### LABORATORY DATA:

Table 1

CBC	3/8 Pre-treatment	3/12 Post-treatment	Reference interval*	Units
Hct	36.7	31.9	36 +/- 7 (22-64)	%
Hgb	13.7	11.1	12 +/- 2.8 (7-21.1)	g/dl
Rbc	4.3	3.67	6+/- 2 (3-16)	x10 <sup>6</sup> /µl
MCV	85.3	87	67 +/- 9 (41-94)	fl
MCHC	37.3	34.9	34 +/- 5 (17-48)	g/dl
PtI	137	142	226 +/- 108 (60-347)	x103/µl
MPV	11.6	10	n/a	fl
WBC	85.4	2.0	11 +/- 6 (3-43)	x103/µl
Seg	(30%) 25.6	(11%) 0.220	5.1 +/- 5.2 (0.6-37.4)	x103/µl
Band	(9%) 7.7	(0%) 0	n/a	x103/µl
Lymph	(3%) 2.6	(32%) 0.6	4 +/- 2.2 (0.9-13.1)	x103/µl
Mono	(0%) 0	(6%) 0.1	0.3 +/- 0.3 (0-1.6)	x103/µl
Eos	(9%) 7.7	(17%) 0.3	1.2 +/- 0.9 (0-5.1)	x103/µl
Baso	(3%) 2.562	(2%) 0.04	0.4 +/- 0.3 (0-1.5)	x103/µl
Others	(46%) 39.284	(32%) 0.6	0	x103/µl
nRBC	2	3	n/a	/100 WBC

<sup>\*</sup> Reference intervals are from "Exotic animal formulary", by Carpenter J.W., Elsevier 4<sup>th</sup> ed. 2012

## **CASE OUTCOME:**

The clinical status of the animal continued to deteriorate with worsening of depression, anorexia and lethargy. The hedgehog died the day after the second CBC was performed and necropsy was performed. Histologic sections of bone marrow collected post mortem.

## **QUESTIONS:**

What are the possible differentials and what features would you use to reach a definitive diagnosis?

What stains would you use to confirm the cell(s) of origin?

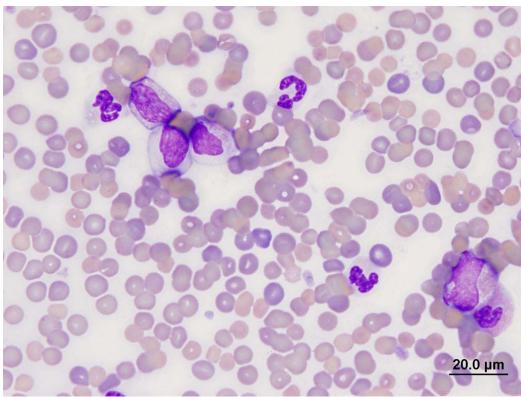

**Figure 1**Peripheral blood from a hedgehog. Modified Romanowsky stain, Original magnification X1000

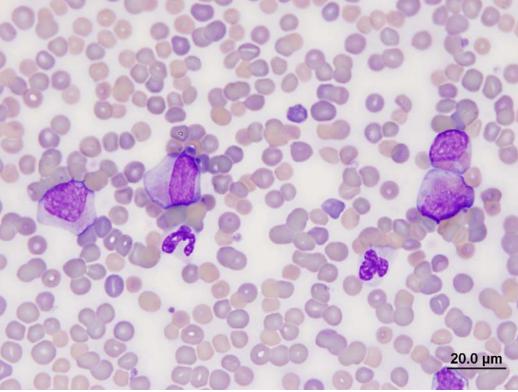

**Figure 2**Peripheral blood from a hedgehog. Modified Romanowsky stain, Original magnification X1000

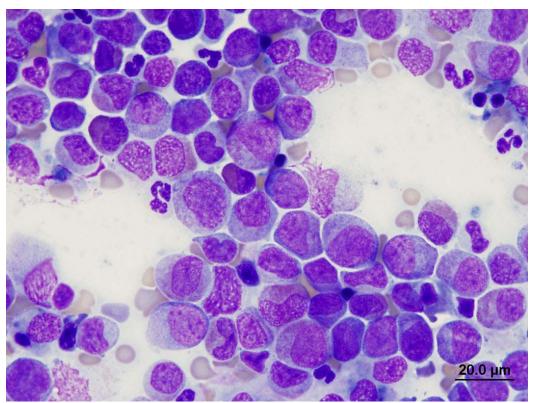

Figure 3
Bone marrow fine needle aspirate from a hedgehog. Modified Romanowsky stain, Original magnification X1000

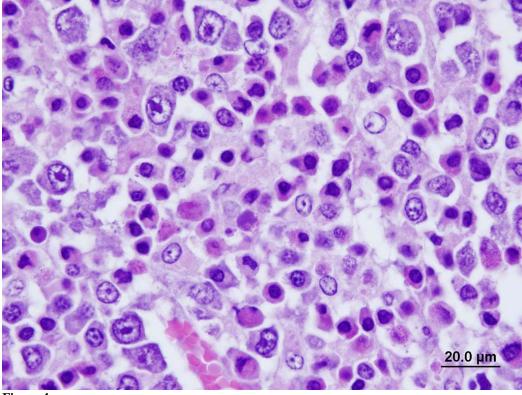

**Figure 4**Histologic section of bone marrow from a hedgehog. Hematoxylin and eosin, Original magnification X1000