AN INTRATHORACIC MASS IN A DOG

C.-C. Sommerey¹, K. Borgeat², J. Archer¹, A. Torrance³.

¹Department of Veterinary Medicine, University of Cambridge, UK;

²Zetland Veterinary Hospital, Bristol, UK;

³Torrance Diamond Diagnostic Services, The Innovation Centre, University of Exeter, UK.

Case presentation 'Suzi'

- Signalment
 - Dog, Labrador Retriever, 3 years and 6 months old, female spayed, 25kg
- History
 - o Post-spay haemorrhage, with anaemia (PCV fell from 33% to 21% within 2 days), heart dysrhythmia and ventricular tachycardia, marked elevation of troponin 30.5ng/mL (reference normal<0.15 ng/mL) which was within reference interval after two weeks.
 - 4 months later there was a pleural effusion (1250mL of fibrinous fluid), pyrexia, weakness and tachycardia.
 Troponin at this time was within the reference interval.
 Ultrasonography shows a soft tissue mass next to the left ventricle.
- Pertinent Haematology, biochemistry and other tests
 - Haematology
 - § Bands $2.88 \times 10^9 / L (0.0-0.3)$
 - \$ Neutrophils 6.09x10 9 /L (3.0-11.5)
 - § Monocytes 1.33x10⁹/L (0.0-1.3)
 - § Platelets 605x10⁹/L (160-500)
 - Cardiac biomarker
 - § Troponin 0.08ng/ml (<0.15)
 - o Pleural fluid
 - § Fluid total protein 27g/L
 - § Fluid albumin 6g/L
 - § Fluid globulin 21g/L
 - § Fluid alb: glob ratio 0.29
 - § Fluid RBC count +++
 - § Fluid WBC count 700/•1
 - § Culture: No growth after 48 hours (including enrichment culture)

Cytology: Pleural fluid, direct smear, Wright stain

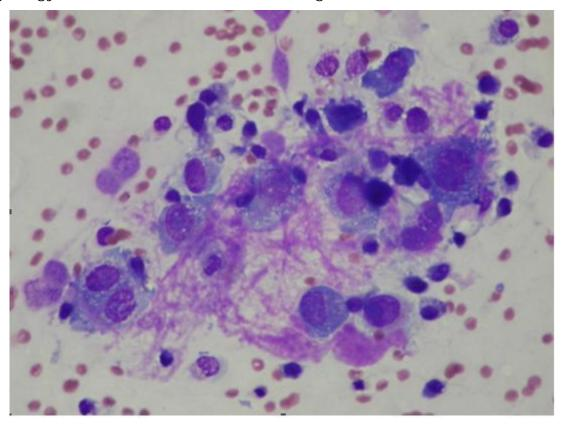

50x oil

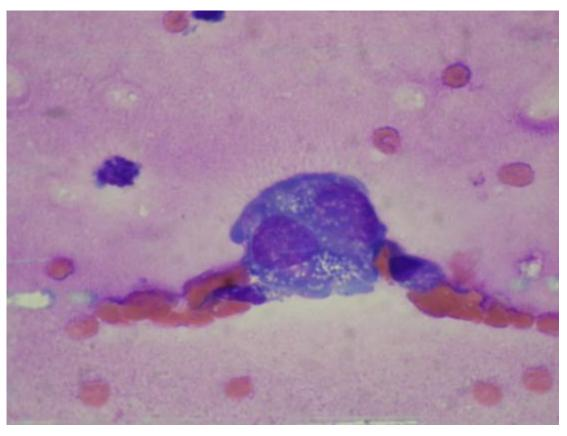

100x oil